Shaving for bowel endometriosis

Dr Danny Chou MBBS, Dr Shevy Perera MBBS, Assoc Prof George Condous MBBS. MD, Assoc Prof Greg Cario MBBS, Dr David Rosen MBBS, Dr Sarah Choi MBBS, Dr Mansour Al-Shamari MBBS, Dr Mujahid Bukhari MBBS

PII: S1553-4650(19)31300-7

DOI: https://doi.org/10.1016/j.jmig.2019.11.012

Reference: JMIG 4010

To appear in: The Journal of Minimally Invasive Gynecology

Received date: 4 September 2019 Revised date: 7 November 2019 Accepted date: 22 November 2019



Please cite this article as: Dr Danny Chou MBBS, Dr Shevy Perera MBBS, Assoc Prof George Condous MBBS. MD, Assoc Prof Greg Cario MBBS, Dr David Rosen MBBS, Dr Sarah Choi MBBS, Dr Mansour Al-Shamari MBBS, Dr Mujahid Bukhari MBBS, Shaving for bowel endometriosis, *The Journal of Minimally Invasive Gynecology* (2019), doi: https://doi.org/10.1016/j.jmig.2019.11.012

This is a PDF file of an article that has undergone enhancements after acceptance, such as the addition of a cover page and metadata, and formatting for readability, but it is not yet the definitive version of record. This version will undergo additional copyediting, typesetting and review before it is published in its final form, but we are providing this version to give early visibility of the article. Please note that, during the production process, errors may be discovered which could affect the content, and all legal disclaimers that apply to the journal pertain.

© 2019 Published by Elsevier Inc. on behalf of AAGL.

Shaving for bowel endometriosis

Dr Danny Chou MBBS ¹
Dr Shevy Perera MBBS²
Assoc Prof George Condous MBBS. MD³
Assoc Prof Greg Cario MBBS ¹
Dr David Rosen MBBS ¹
Dr Sarah Choi MBBS ¹
Dr Mansour Al-Shamari MBBS ¹
Dr Mujahid Bukhari MBBS ¹

- 1-Sydney Women's Endosurgery Centre, Sydney, Australia
- 2-Sydney Colorectal, Sydney, Australia
- 3-OMNI Ultrasound and Gynaecological Care, Sydney, Australia

Downloaded for Anonymous User (n/a) at Dokuz Eylül University For personal use only. No other uses without permission.

Corresponding Author:

Dr Danny Chou

Sydney Women's Endosurgery Centre St George Private Hospital Suite 6A, Level 5, 1 South St Kogarah, NSW Australia

dannychou@hotmail.com

Authors declare no conflict of interest as per Conflict of Interest statements provided separately by each of the authors.

Institutional Review Board approval was not required for this manuscript.

Objective: To demonstrate laparoscopic shaving of deeply infiltrative endometriosis affecting rectosigmoid colon with particular emphasis on the anatomical and technical aspects of the procedure.

Design: Stepwise demonstration of the technique with narrated video footage.

Setting:

Intestinal involvement by deep endometriosis is estimated to occur in 8-12%, with 90% being located in the colorectal segment. Deep endometriosis of rectosigmoid is defined as involving the muscular layer of the bowel wall, usually >5mm deep, thus excluding superficial lesions that only affect the serosa layer. In cases where medical therapy is unsatisfactory, rectosigmoid deep endometriosis can be surgically managed by 3 recognized surgical techniques: 1) rectal shaving, 2) disc excision and 3) segmental resection. There are helpful recommendations for different approaches based on characteristics of the lesion including the size, length, depth of invasion, circumference of the rectum involved, number of lesions amongst other factors [1]. Rectal shaving is well suited for smaller lesion, typically < 3 cm and a control of the control involves "shaving" the lesion in the affected muscular layer of the bowel wall off the mucosa, ideally without entering the bowel lumen. It has lower rates of perioperative complication and less chance of long-term postoperative bladder and bowel dysfunctions [2].

Intervention:

This video will demonstrate and highlight anatomical and technical aspects of following important steps of the procedures:

- 1. Suspension of ovaries
- 2. Mobilisation of diseased segment of the rectum.
- 3. Shaving of the lesions, with pertinent comments at different stage of nodule excision.
- 4. Checking for integrity of bowel wall.
- 5. Suture of the muscularis defect after excision of lesion from muscularis layer of the bowel.

Conclusion:

Shaving for bowel endometriosis is a more conservative procedure with lower rates of perioperative complication and less likely to result in long-term bladder and bowel dysfunctions compared to alternatives thus would be preferable and recommended for appropriate lesions.

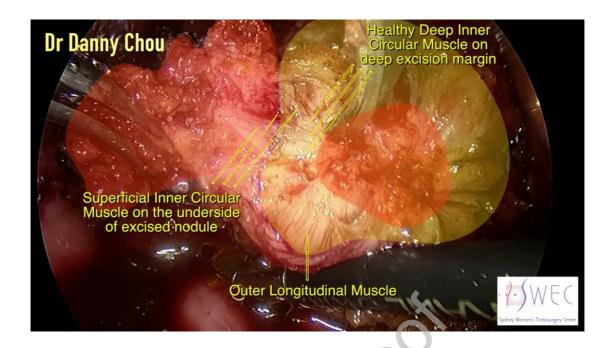

Downloaded for Anonymous User (n/a) at Dokuz Eylül University For personal use only. No other uses without permission.

References

- 1. Abrao M, Petraglia F, Falcone T, Keckstein J, Osuga Y, Chapron C. Deep endometriosis infiltrating the recto-sigmoid: critical factors to consider before management. Hum Reprod Update. 2015 May-Jun; 21(3): 329-39
- 2. Abo C, Moatassim S, Marty N, et al. Postoperative complications after bowel endometriosis surgery by shaving, disc excision, or segmental resection: a three-arm comparative analysis of 364 consecutive cases. Fertility and Sterility 2018, 109 (1): 172-178.e1

Downloaded for Anonymous User (n/a) at Dokuz Eylül University For personal use only. No other uses without permission.